

ATUALIZA²¹

CIRCUITO NACIONAL DA RADIOLOGIA

PROVA 01

CASO 05



Colégio Brasileiro de Radiologia
e Diagnóstico por Imagem

P1/C5

MEDICINA INTERNA

SOCIEDADE GOIANA DE RADIOLOGIA
EQUIPE RADIOLOGIA RAIZ DO PÉ RACHADO

Informações clínicas:

- 26 anos, sexo feminino.
- Achado incidental de lesão pancreática.
- Histórico de Covid-19 há 01 mês.
- Nega história de pancreatite.
- Nega cirurgias prévias.

Axial T2

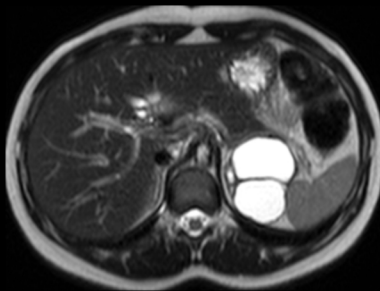

Axial T2

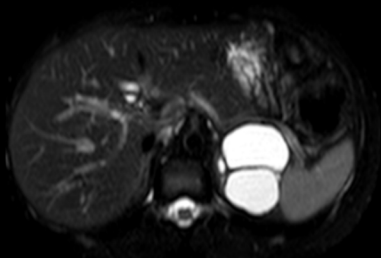

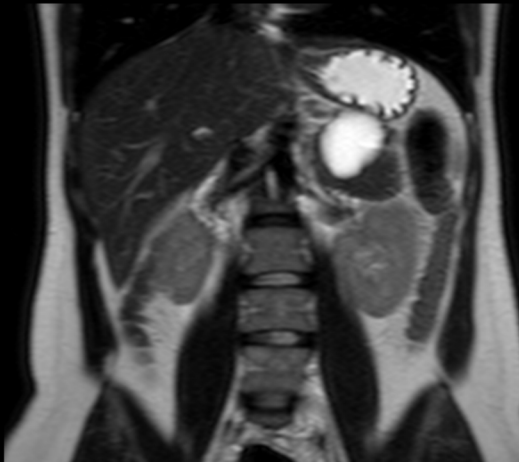

Coronal T2

P1/c5

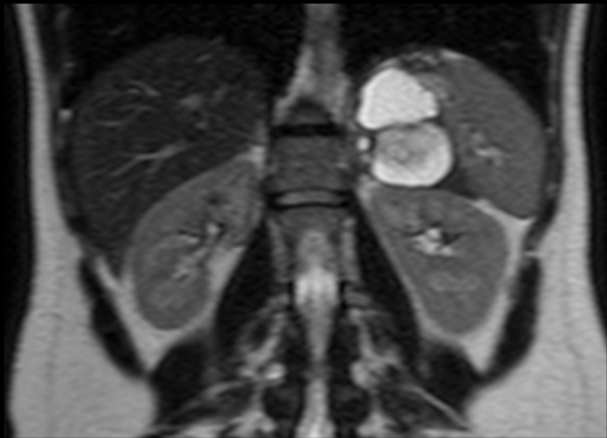

Coronal T2

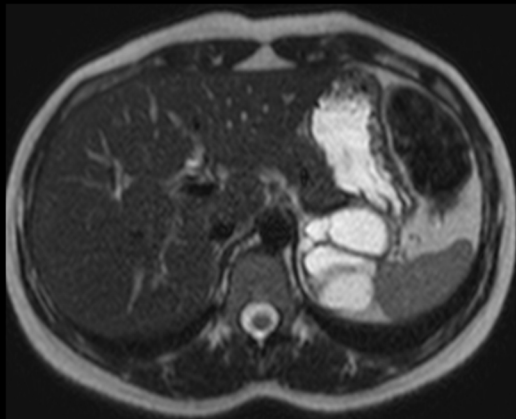

Axial T2

P1/c5



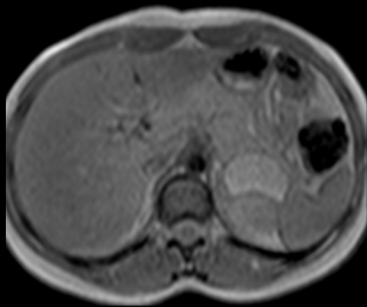

in-phase



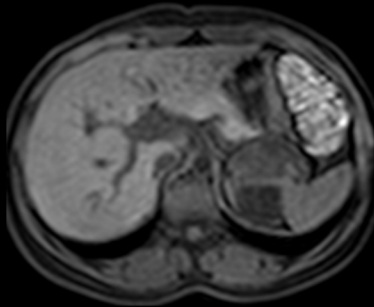

T1 fat-sat



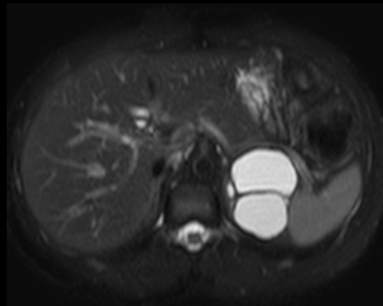

T2- SPIR



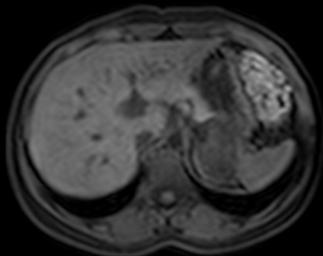

sem contraste



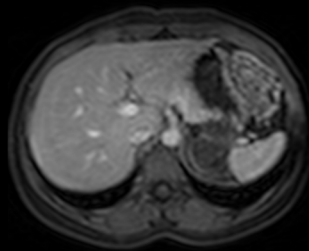

portal



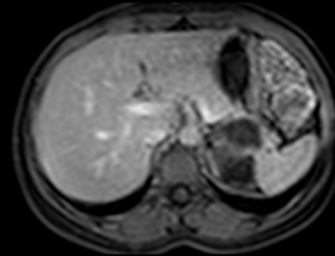

tardia



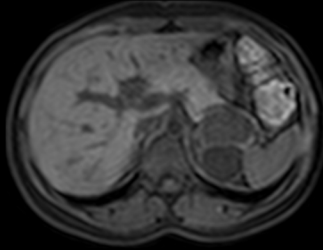

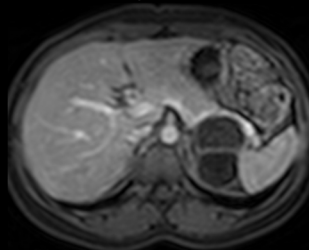

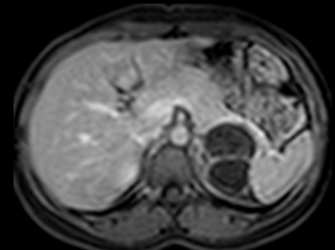

P1/c5



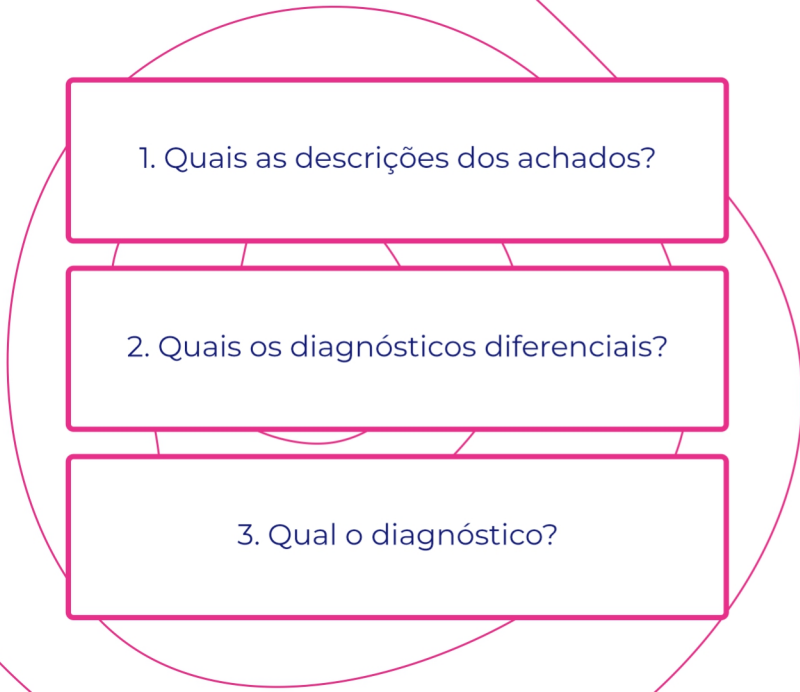

1. Quais as descrições dos achados?

2. Quais os diagnósticos diferenciais?

3. Qual o diagnóstico?

ATUALIZA²¹

CIRCUITO NACIONAL DA RADIOLOGIA

Esperamos que este caso
gere boas discussões.

**CAPRICHE NAS RESPOSTAS
E BOA SORTE!**



Colégio Brasileiro de Radiologia
e Diagnóstico por Imagem