

ATUALIZA²¹

CIRCUITO NACIONAL DA RADIOLOGIA

PROVA04

CASO 15



Colégio Brasileiro de Radiologia
e Diagnóstico por Imagem

P4/C15

MEDICINA INTERNA

ASSOCIAÇÃO GAÚCHA DE RADIOLOGIA

EQUIPE “BAH!”

DADOS CLÍNICOS

- Paciente feminina, 84 anos.
- Dor no hipocôndrio direito há 3 meses.
- Abaulamento da parede abdominal.
- Nega febre, alteração ponderal, icterícia, colúria ou acolia.
- Nega comorbidades
- Colonoscopia e EDA normais

Pré



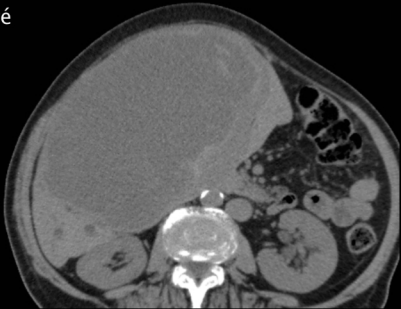

Arterial

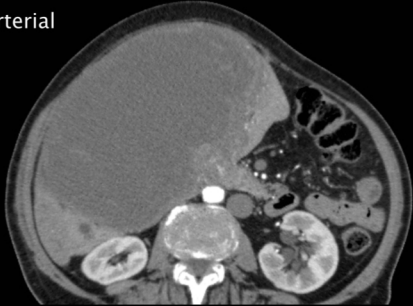

Venosa



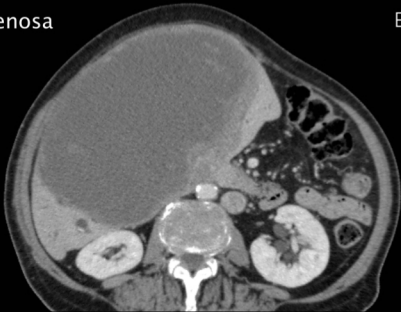

Equilíbrio



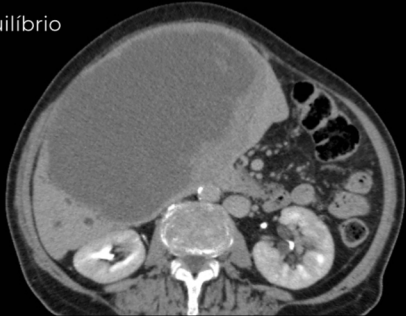

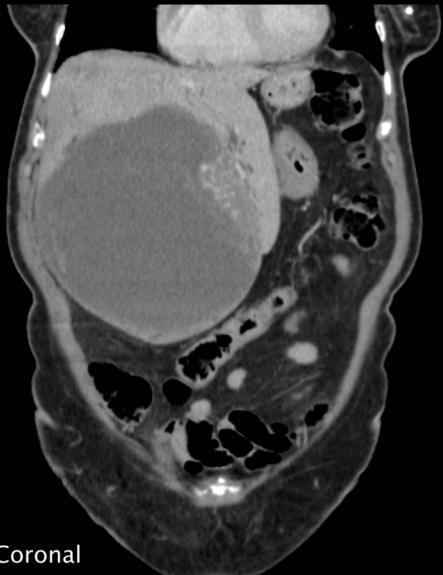

Coronal

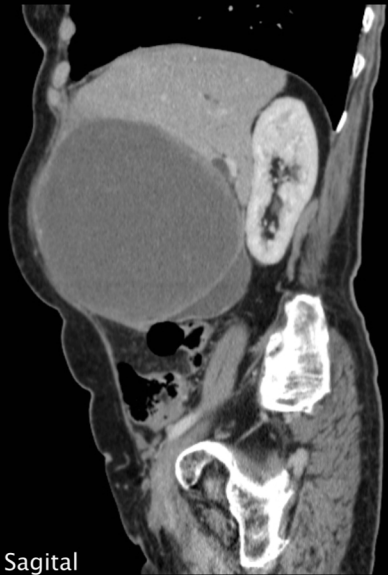

Sagittal

P4/c15



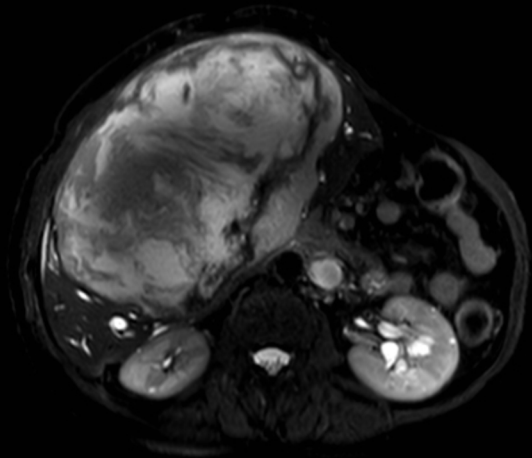

T2 Fat Sat



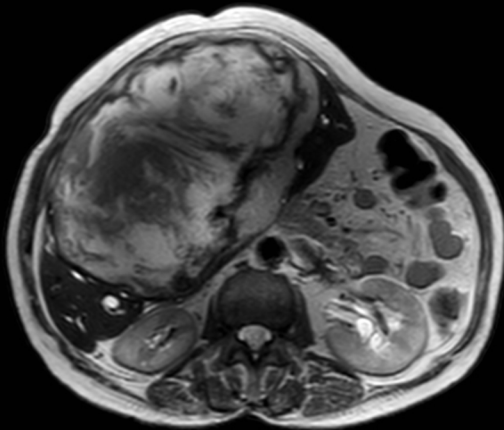

T2

P4/c15

GRE IN-PHASE

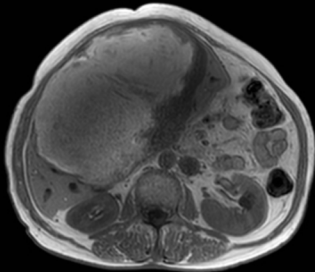

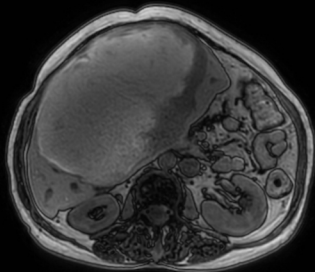

GRE OUT-OF-PHASE

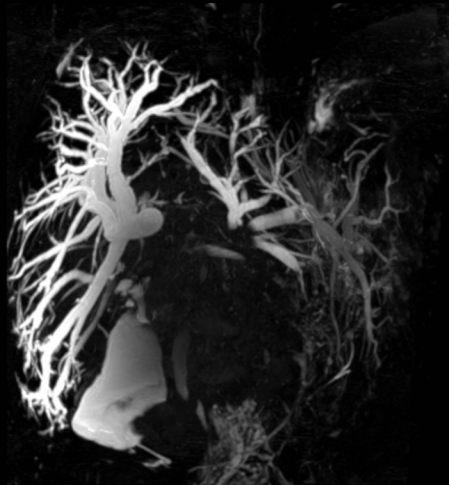

ColangioRM

P4/c15



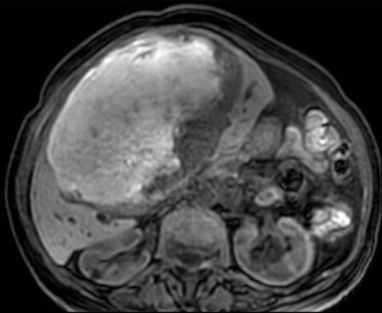

Pré



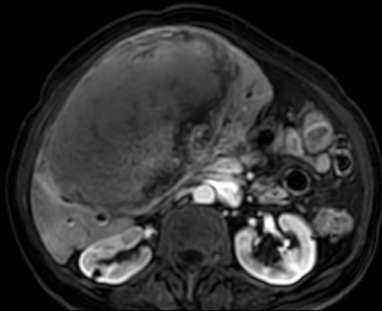

Arterial

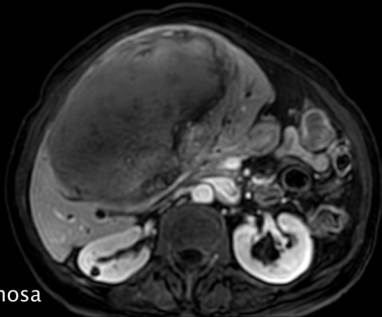

Venosa



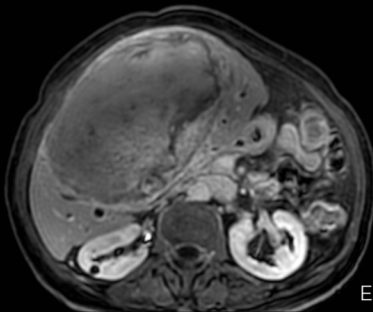

Equilíbrio

P4/c15



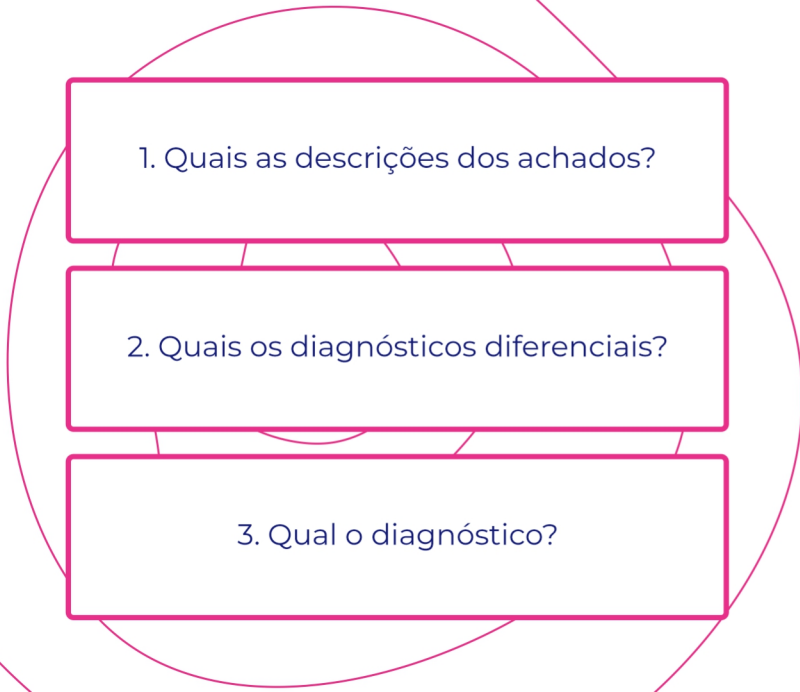

1. Quais as descrições dos achados?

2. Quais os diagnósticos diferenciais?

3. Qual o diagnóstico?

ATUALIZA²¹

CIRCUITO NACIONAL DA RADIOLOGIA

Esperamos que este caso
gere boas discussões.

**CAPRICHE NAS RESPOSTAS
E BOA SORTE!**



Colégio Brasileiro de Radiologia
e Diagnóstico por Imagem