

ATUALIZA²¹

CIRCUITO NACIONAL DA RADIOLOGIA

PROVA04

CASO 17



Colégio Brasileiro de Radiologia
e Diagnóstico por Imagem

P4/C17

NEURORRADIOLOGIA

SOCIEDADE DE RADIOLOGIA
DO RIO GRANDE DO NORTE
EQUIPE VIVA A CIÊNCIA!

DADOS CLÍNICOS

- ID: Sexo feminino, 43 anos.
- HDA: Apresentou crise epiléptica focal com origem no lobo occipital.
- Antecedentes patológicos: Sem comorbidades.
- Ao exame neurológico: Quadrantopsia inferior direita.
- Exame complementar: LCR normal

1º EXAME EM 21/08/2020



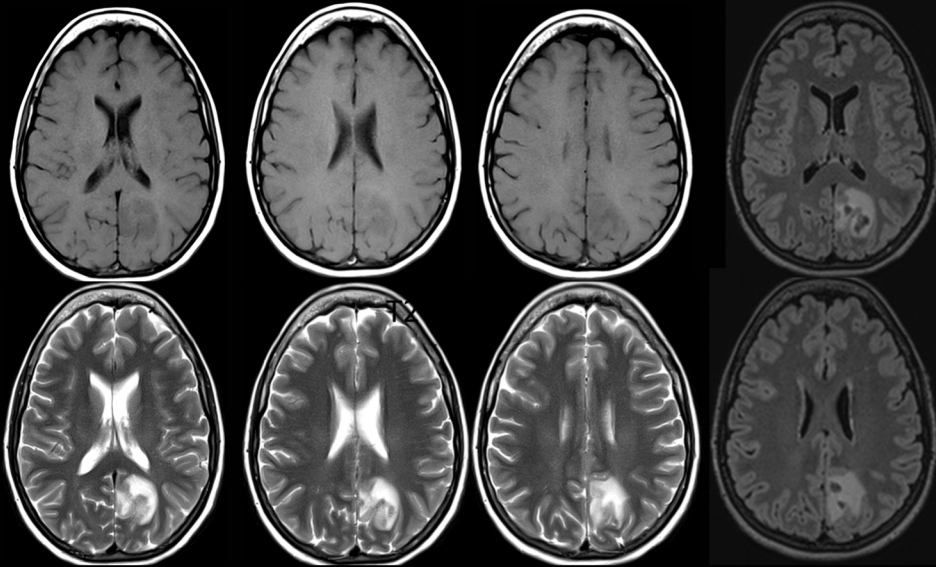

P4/c17

1º EXAME EM 21/08/2020

DIFUSÃO

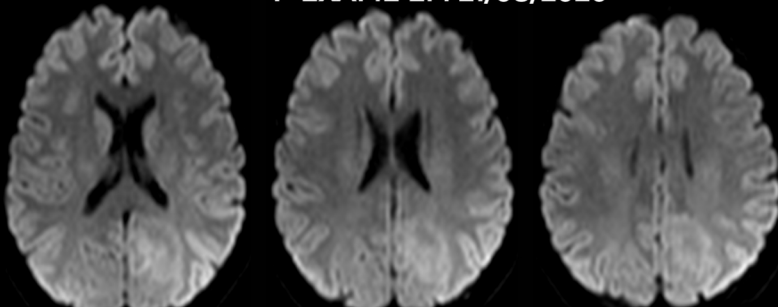

ADC MAP



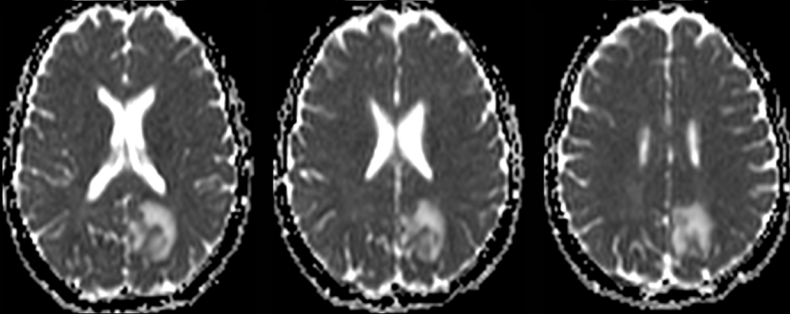

P4/c17

T1 + GD



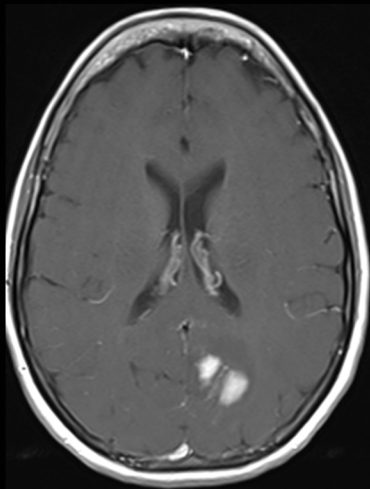

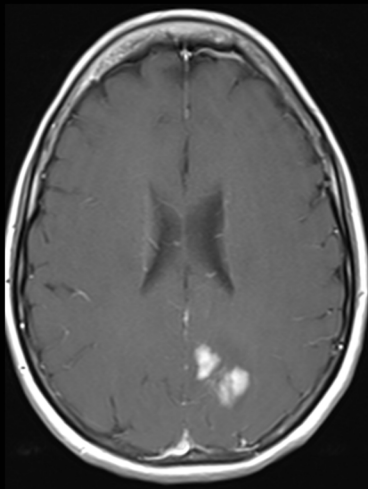

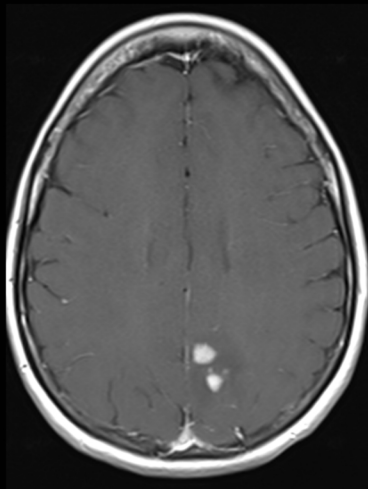

P4/c17

PERFUSÃO-CBV



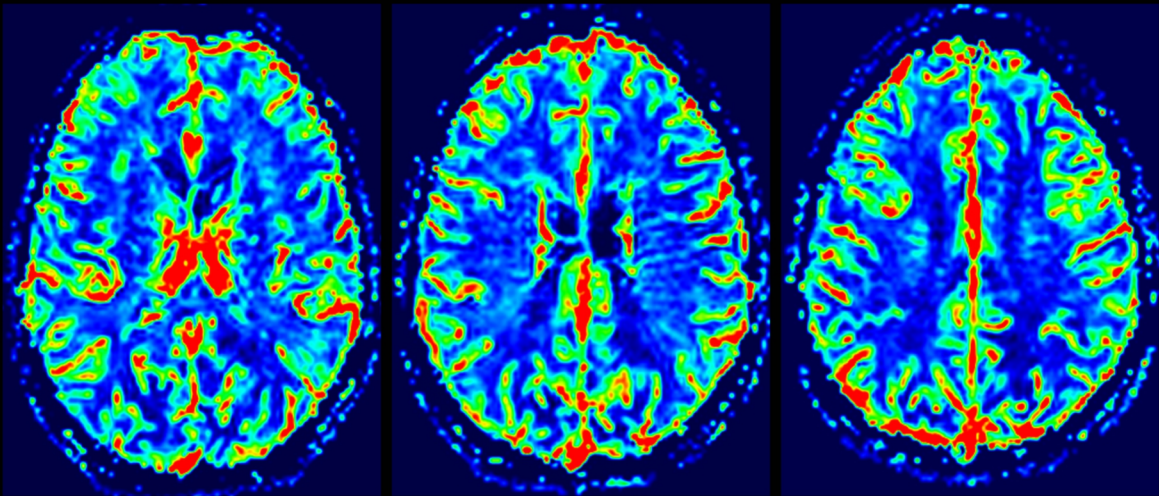

P4/c17

2º EXAME EM 09/09/2020 • PÓS-BIÓPSIA



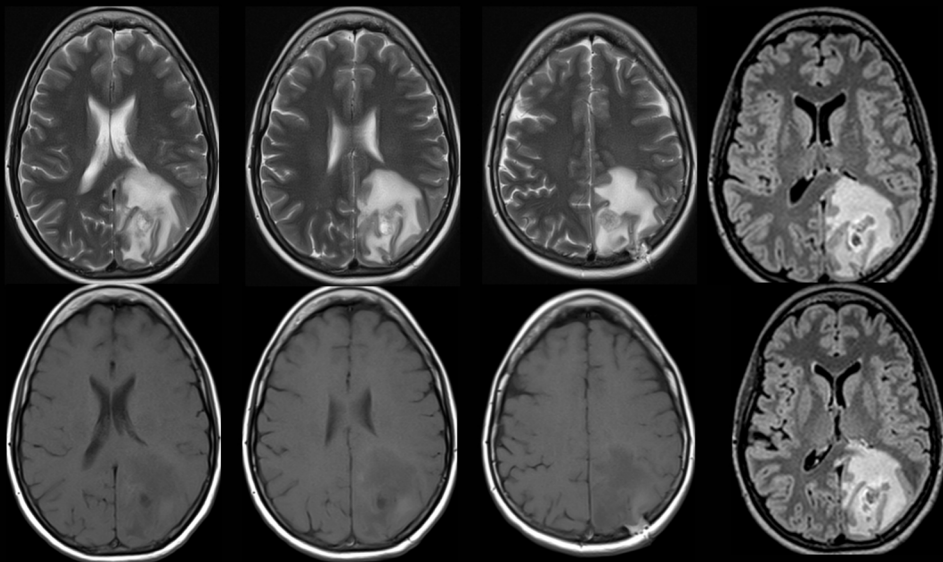

P4/c17

2º EXAME EM 09/09/2020 • PÓS-BIÓPSIA

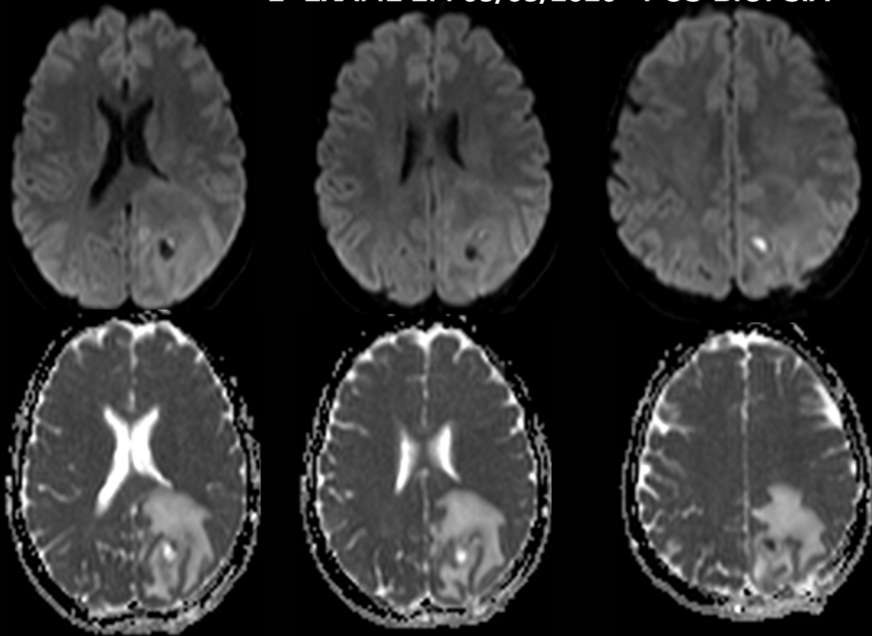

P4/c17

SWI

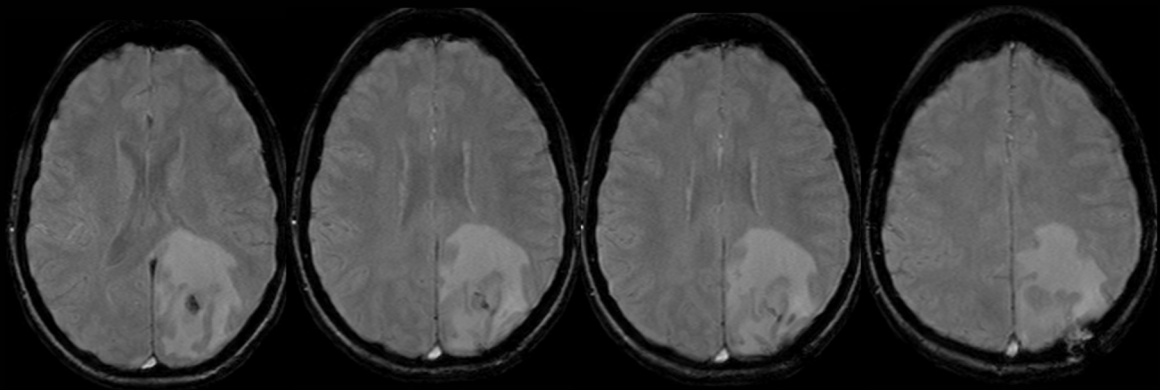

P4/c17

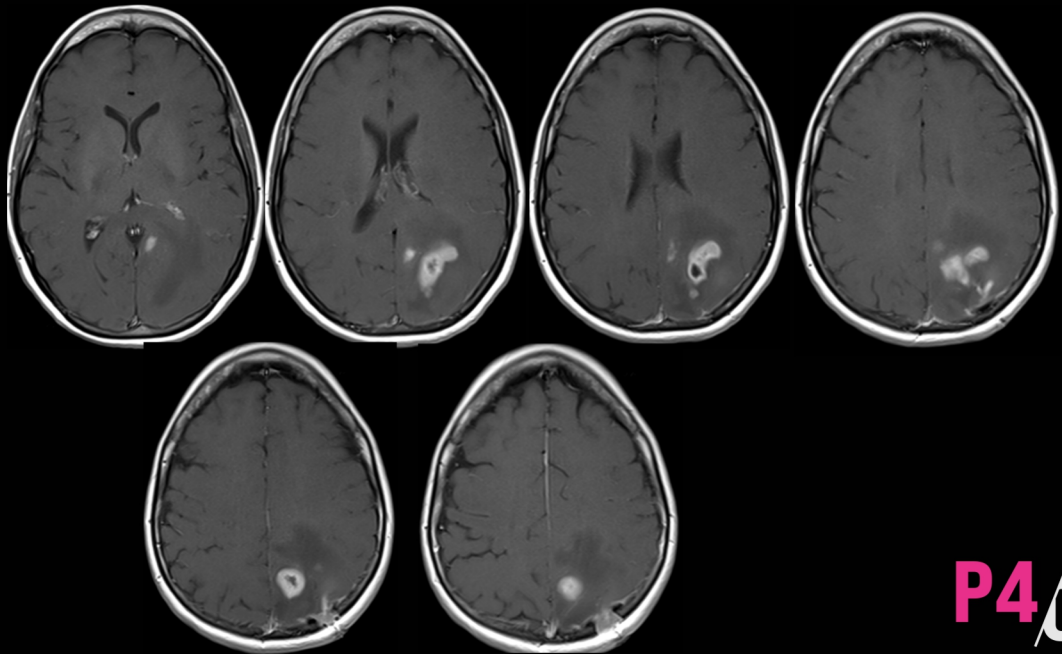

P4/c17

3º EXAME EM 06/10/2020: APÓS TRATAMENTO COM ANTIFÚNGICOS

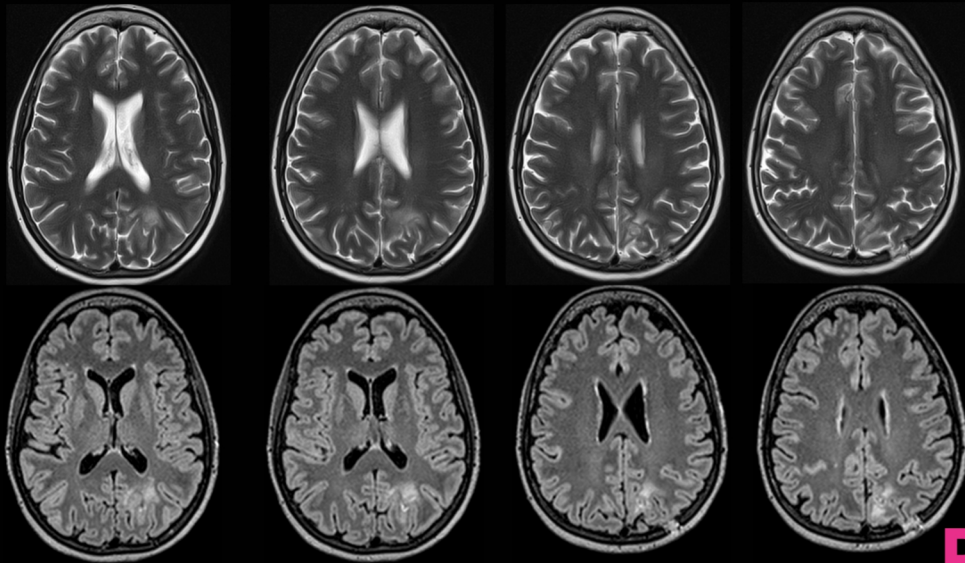

P4/c17



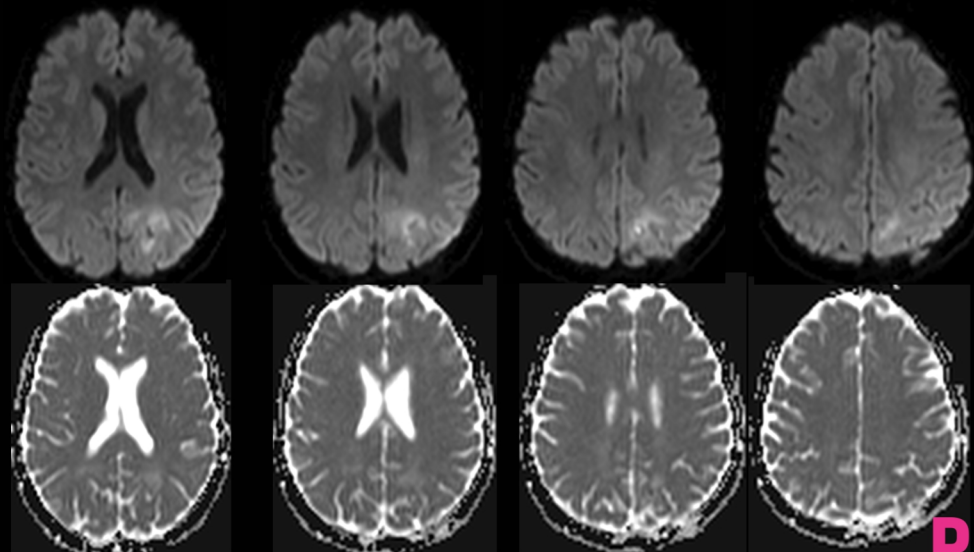

P4/C17

3º EXAME EM 06/10/2020: APÓS TRATAMENTO COM ANTIFÚNGICOS



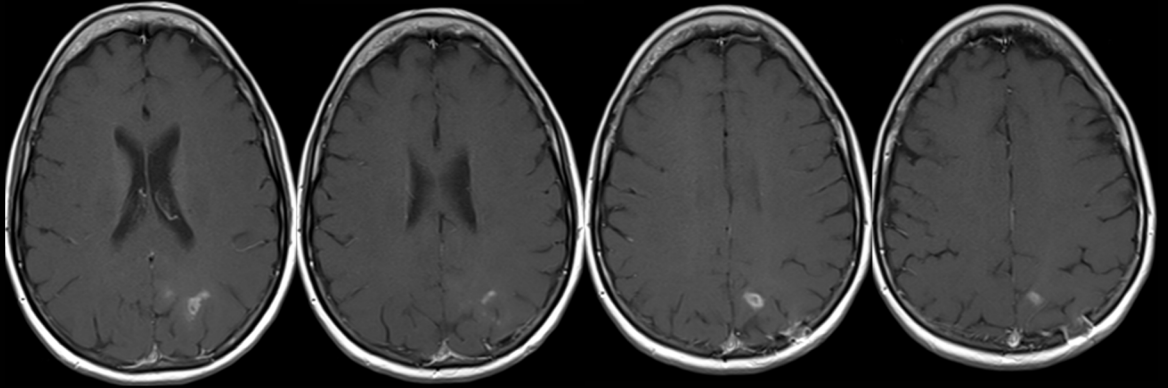

P4/c17

4º EXAME EM 30/10/2020: RETORNO DOS SINTOMAS

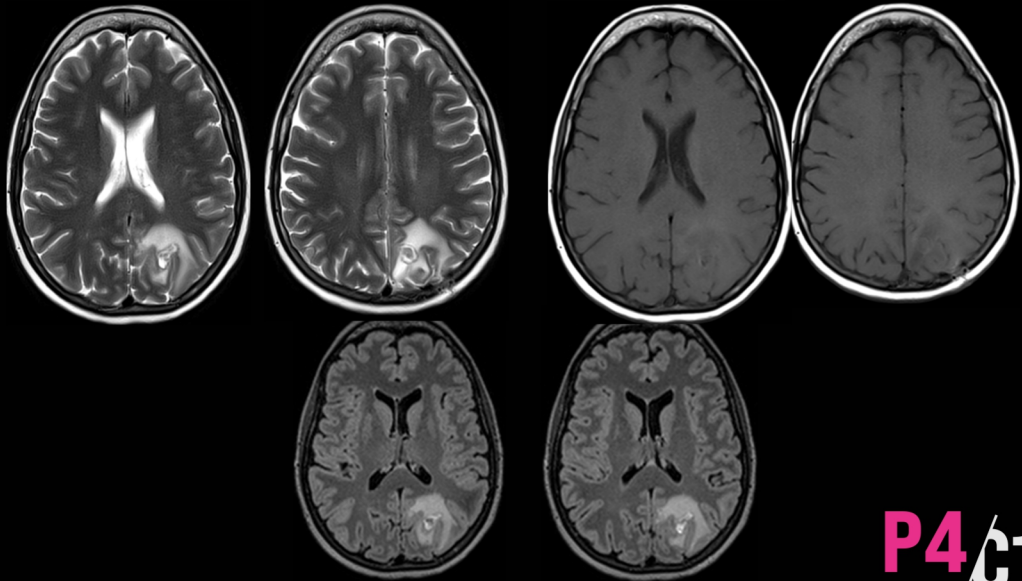

P4/c17

4º EXAME EM 30/10/2020: RETORNO DOS SINTOMAS



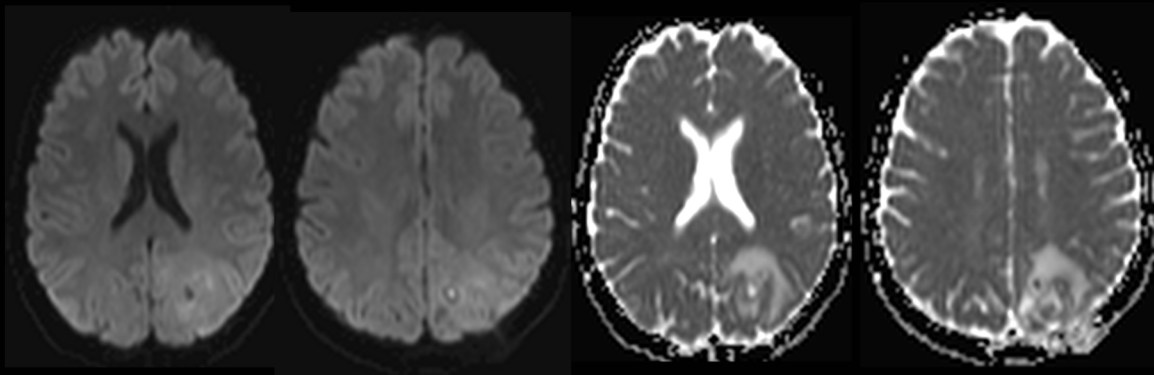

P4/c17



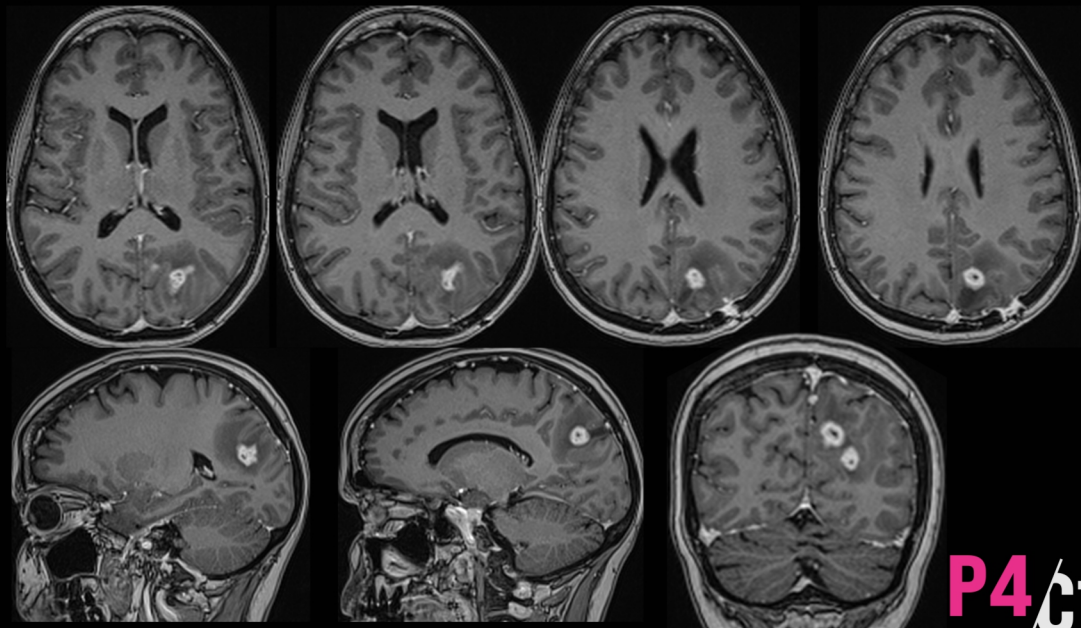

P4/c17



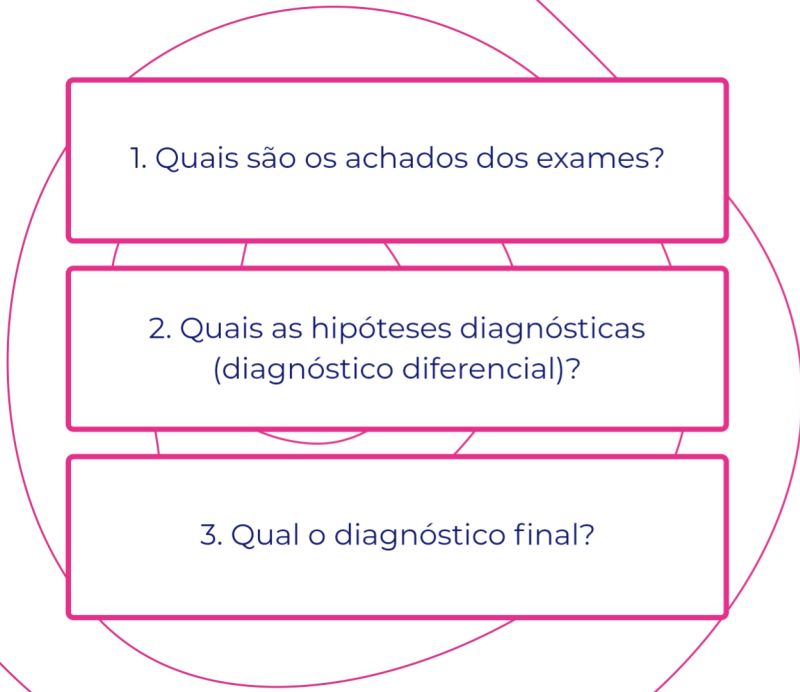

1. Quais são os achados dos exames?

2. Quais as hipóteses diagnósticas
(diagnóstico diferencial)?

3. Qual o diagnóstico final?

ATUALIZA²¹

CIRCUITO NACIONAL DA RADIOLOGIA

Esperamos que este caso
gere boas discussões.

**CAPRICHE NAS RESPOSTAS
E BOA SORTE!**



Colégio Brasileiro de Radiologia
e Diagnóstico por Imagem